DOI: 10.9739/uvcd.2014-42114 www.turkishjournalofvascularsurgery.org

Surgical approach to left common carotid arterial dissection complicated during endovascular intervention in a patient with takayasu disease: Case report and review of literature

Kürşad Öz¹, M. Özer Ulukan¹, Aydın Yıldırım², Ersin Erek³

¹Department of Cardiovascular Surgery, İstanbul Mehmet Akif Ersoy Thoracic and Cardiovascular Surgery Training and Research Hospital, İstanbul, Turkey ²Department of Cardiology, İstanbul Mehmet Akif Ersoy Thoracic and Cardiovascular Surgery Training and Research Hospital, İstanbul, Turkey ³Department of Cardiovascular and Pediatric Cardiovascular Surgery, Acıbadem University Medical Faculty, Atakent Hospital, İstanbul, Turkey

ABSTRACT

Takayasu arteritis is a rare vasculitis of unknown etiology. Inflammation primarily involves aorta and its branches in this disease. In our case, multislice computerized tomographic angiography showed total occlusion of right, and critical stenosis of left internal carotid and proximal part of left subclavian arteries. A conventional angiography was planned to implant a stent to left internal carotid artery, and to screen any coronary lesions. There was osteal stenosis of left anterior descending artery (LAD) on coronary angiography. Takayasu arteritis was diagnosed regarding Ishikawa criteria, and the patient was administered corticosteroids. After 3 weeks of corticosteroid treatment, it was decided to implant a stent to LAD and left internal carotid artery. Although coronary intervention was successful, the carotid intervention with stent was unsuccessfully due to rupture of the intimal plaque. The patient was taken into operating room urgently due to stent failure. First, saphenous vein was prepared from upper segment of knee of left leg. However diameter of the vein was insufficient to be used as a vascular graft. Left internal carotid artery was reconstructed with a patch of saphenous vein. Additionally, a cross over bypass was performed from right common carotid artery to left common carotid artery using a 7 mm polytetrafluoroethylene graft over saphenous vein.

Keywords: Carotid dissection; endovascular intervention; Takayasu disease.

Takavasu arteritis (TA) is a rare vasculitis of unknown etiology. In TA, the inflammation primarily involves aorta and its main branches, but rarely damages pulmonary artery. The main intention of treatment is to control inflammation and to prevent further damage to the blood vessels, however the disease may lead to stenosis or aneurysms and eventually may cause death due to rupture of thoracic aorta.^[1,2] Surgery may be needed in those cases. Recently, surgical approaches are performed less owing to improvement of endovascular techniques in management of stenosis or aneurysms of arteries. Surgical reconstruction techniques usually include carotico-subclavian bypass and transposition in cervical vascular approaches. Carotico-carotid bypass and axillo-axiller bypass are rarely performed techniques for cervical vascular pathologies.

CASE REPORT

Our case was 39-year-old female, and she had dizziness and syncope, and weakness in her left arm. Her symptoms became more severe in the previous month, and she had two syncope attacks in the previous six months. On examination, she had no pulse in her left upper extremity, and a systolic murmur at left side of neck on auscultation. Laboratory tests revealed a high sedimentation rate and C-reactive protein level. Electrocardiography showed T wave negativity at anteroseptal derivations (V1-V3). There were no pathological findings on echocardiography, and the movements of heart walls were normal. Multislice cervical computerized tomographic angiography revealed total occlusion of

Received: October 17, 2014 Accepted: February 16, 2015 Published online: January 25, 2016

Correspondence: Kürşad Öz, MD. İstanbul Mehmet Akif Ersoy Göğüs Kalp ve Damar Cerrahisi Eğitim ve Araştırma Hastanesi Kalp ve Damar Cerrahisi Kliniği, 34303 Küçükçekmece, İstanbul, Turkey. e-mail: drkursadoz@gmail.com

Citation:

Öz K, Ulukan MÖ, Yıldırım A, Erek A. Surgical approach to left common carotid arterial dissection complicated during endovascular intervention in a patient with takayasu disease: Case report and review of literature. Turk J Vasc Surg 2019;28(1):42-45

©2019 National Vascular and Endovascular Surgery Society. All rights reserved.

right internal carotid artery (ICA), and critical stenosis of left ICA as well as stenosis of proximal part of left subclavian artery (Figure 1a, b). Osteal stenosis of left anterior descending artery (LAD) was detected on coronary angiography. Takayasu arteritis was diagnosed regarding Ishikawa criteria, and the patient was administered corticosteroids. After 3 weeks of corticosteroid treatment, it was decided to implant a stent to LAD and left ICA. The stent implantation to LAD was successful whereas intervention to left common carotid artery was unsuccessful due to osteal dissection that occurred due to rupture of the plaque (Figures 1c, d). The patient was taken into operating room urgently due to stent failure. A written informed consent was obtained from the patient.

Operative technique

Under general anesthesia, an incision parallel to medial site of sternocleidomastoid muscle was made on both sides of the neck. Bilateral carotid arteries were dissected after injection of 5000 IU heparin. A 7 mm ringless PTFE graft was anastomosed end to side to right CCA due to inappropriate calibration of vena saphena magna. The other end of the graft was tunneled pretracheally to the left side, and via Inahara carotid shunt, distal perfusion of left ICA was supplied through the graft (Figure 1e). Proximal segment of ICA was enlarged with saphenous vein, and then distal part of the graft was anastomosed to vein patch. During operation, cerebral oxygenation was monitored via near infrared spectroscopy (NIRS, INVOS 5100, Cerebral Oximeter). The patient was followed up in the intensive care unit for one day, and then she was transferred to inpatient clinic. She was discharged on postoperative 5 day without any cardiac or neurological complications.

DISCUSSION

TA is a rare form of vasculitis and it generally involves aorta and its main branches. It is usually seen in young females. Previous studies showed that

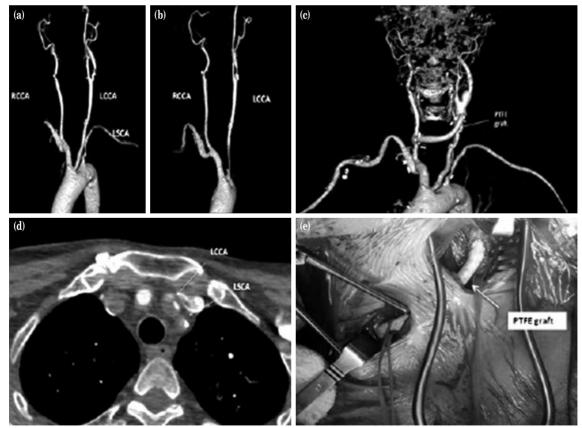

Figure 1. (a) Total occlusion of right internal carotid artery, and 90% stenosis of left internal carotid and proximal part of left subclavian arteries. (b) Iatrogenic dissection of the proximal segment of left common carotid artery on multislice computerized tomography angiography. (c) Postoperative control angiography of caroticocarotid bypass. (d) Three dimentional appearance of dissection of left common carotid artery after an unsuccessful endovascular procedure. (e) Peroperative appearance of carotico-carotid bypass performed using a 7 mm ringless polytetrafluoroethylene graft between right and left common carotid arteries.

most frequently affected arteries were supraaortic arteries including innominate, carotid, and vertebral arteries, with an incidence of 31-54%.^[1,2] The clinical findings vary from asymptomatic form to stroke.^[3] Clinical findings, severity of vasculitis and increased number of damaged arteries increase mortality and morbidity of surgical interventions. Although patency of surgically managed arteries is higher, postoperative complications are fewer and less severe in endovascular interventions.^[4] Neurological findings of TA occur due to the stenosis of aortic arc and cervical arteries. These symptoms include dizziness, headache, visual impairment, transient ischemic attack and stroke.^[5]

First-line treatment of TA is immunosuppression, primarily with corticosteroids. With glucocorticoid treatment, remission occurs in 40-60% of the patients. About 40% of all steroid-resistant patients respond to the addition of cytotoxic agents. Approximately 20% of all patients are resistant to any kind of treatment.^[6] Therefore, aggressive medical and surgical treatment is required for patients suffering from major complications, and a progressive disease course. Recent advancements in medical and surgical treatments, including endovascular interventions, have improved the prognosis of patients with TA. Surgical interventions are also performed in severely occluded or dilated arteries.^[7] Sharma et al.^[8] reported that the noncompliant and fibrotic nature of the vessel walls in TA requires higher balloon inflation pressure, and this may render the vessel wall to increased risk of injury. Stenotic vessels in TA were often long lesions, and it has been noted that higher rates of restenosis correlate with the length of lesions in both atherosclerosis and TA. Better results of percutaneous transluminal angioplasty in TA were observed in renal arteries when lesions were short and focal. However, long-term follow-up of stent patency and the management of restenosis are the most difficult issues to be faced in the future. Bypass surgery remains the gold standard for achieving long-term patency. Endovascular treatment provides symptom relief in a shorter period for those who are reluctant to undergo this operation. Moreover, physicians should always preserve the anastomosis sites for future bypass surgery when they perform endovascular stent placement.^[9] There have been sporadic cases of drug eluting stents (DES) implantation over carotid arteries in TA. The long-term patency rates have been variable, and further studies are needed to determine the effectiveness of DES in those patients.^[10] In their large series on patients with TA, Berguer et al.[11] reported that 27% of surgical interventions on 173 patients were

supratruncal, and most of these procedures were subclavian-carotid bypass graft. Only 4 (2%) of 182 operations on 173 cases were carotico-carotid bypass graft in 16 years.

This procedure is useful if endovascular interventions and direct reconstructions are unavailable, and if left subclavian artery is occluded or stenosed. Graft can be crossed over to other side from retrotracheal or pretracheal regions, as done in our case.

In case of total occlusion of opposite internal carotid artery, a carotico-carotid crossover bypass can be applied safely without any need for sternotomy, as in our case.

Declaration of conflicting interests

The authors declared no conflicts of interest with respect to the authorship and/or publication of this article.

Funding

The authors received no financial support for the research and/or authorship of this article.

REFERENCES

- 1. Lie JT. Pathology of isolated nonclassical and catatrosphic manifestations of Takayasu arteritis. Int J Cardiol 1998;66 Suppl 1:S11-21.
- Kieffer E, Chicce L, Bertal A, Koskas F, Bahini A, Bletry O, et al. Descending thoracic and thoracoabdominal aortic aneurysm in patients with Takayasu's disease. Ann Vasc Surg 2004;18:505-13.
- 3. Ishikawa K. Diagnostic approach and proposed criteria fort he clinical diagnosis of Takayasu's Arteriopathy. J Am Coll Cardiol 1988;12:964-72.
- 4. Giodano JM. Surgical treatment of Takayasu's arteritis. Int J Cardiol 2000;75 Suppl 1:S123-8.
- Wang KQ, Wang ZG, Yang BZ, Yuan C, Zhang WD, Yuan B, et al. Long-term results of endovascular therapy for proximal subclavian arterial obstructive lesions. Chin Med J (Engl) 2010;123:45-50.
- 6. Maksimowicz-McKinnon K, Clark TM, Hoffman GS. Limitations of therapy and a guarded prognosis in an American cohort of Takayasu arteritis patients. Arthritis Rheum 2007;56:1000-9.
- Matsuura K, Ogino H, Kobayashi J, Ishibashi-Ueda H, Matsuda H, Minatoya K, et al. Surgical treatment of aortic regurgitation due to Takayasu arteritis: long-term morbidity and mortality. Circulation 2005;112:3707-12.
- 8. Sharma S, Rajani M, Kaul U, Talwar KK, Dev V, Shrivastava S. Initial experience with percutaneous transluminal angioplasty in the management of Takayasu's arteritis. Br J Radiol 1990;63:517-22.
- 9. Tyagi S, Singh B, Kaul UA, Sethi KK, Arora R, Khalilullah M, et al. Balloon angioplasty for renovascular

hypertension in Takayasu's arteritis. Am Heart J 1993;125:1386-93.

10. Sharma BK, Jain S, Bali HK, Jain A, Kumari S. A followup of balloon angioplasty and de novo stenting in Takayasu arteritis. Int J Cardiol 2000;75 Suppl 1:S147-52.

 Berguer R, Morasch MD, Kline RA, Kazmers A, Friedland MS. Cervical reconstructions of the supra-aortic trunks: a 16-year experience. J Vasc Surg 1999;29:239-46.