# Outcomes of endovascular aortic aneurysm repair in octogenarians with hostile iliac artery anatomy

Hasta iliyak arter anatomili oktogeneryanlarda endovasküler aort anevrizması tamiri sonuçları

Adnan Taner Kurdal, Dilşad Amanvermez Şenarslan, Funda Yıldırım, Ahmet İhsan İşkesen, Mustafa Cerrahoğlu, Ömer Tetik

Department of Cardiovascular Surgery, Medicine Faculty of Manisa Celal Bayar University, Manisa, Turkey

#### ABSTRACT

**Objectives:** This study aims to evaluate the outcomes following endovascular aortic aneurysm repair (EVAR) in octogenarian patients with hostile artery anatomy (HAA) and compare the one-year results of octogenarian patients with favorable artery anatomy (FAA) or HAA after EVAR.

**Patients and methods:** Thirty-one consecutive octogenarian male patients (mean age 82±1.8 years; range 81 to 89) operated between January 2013 and January 2017 for abdominal aortic aneurysm (AAA) were analyzed retrospectively and divided into two groups as FAA or HAA. HAA was defined as presence of aneurysm at any point in iliac arteries ( $\geq$ 17 mm in males,  $\geq$ 15 mm in females), severe ( $\geq$ 50%) artery stenosis, or severe tortuosity of iliac artery. Patients' demographic data, operation details, 30-day, and one-year outcomes were recorded.

**Results:** Of the 31 patients, 14 (45%) had HAA. Technical success for both groups was 100%. Type 1a endoleak was not seen on control angiography in both groups. More adjunctive intraoperative procedures were necessary for type 1b endoleaks in patients with HAA (p=0.019). Total usage of contrast agent was higher in HAA group (p=0.014). At 30-day follow-up, creatinine level was higher in HAA group (p=0.009). Four patients with HAA developed acute kidney failure (p=0.034). Durations of operation and hospital stay were longer in HAA group (p=0.041, p=0.019). At one-year follow up, no significant difference was found between two groups in all-cause mortality. Three patients with HAA still undergo dialysis for chronic renal failure (p=0.042).

**Conclusion:** Abdominal aortic aneurysm repairs were found to be associated with more requirement of adjunctive procedures, more contrast agent usage, higher creatinine levels, more frequent development of kidney failure, and prolonged duration of hospital stay in octogenarian patients with HAA compared to those with FAA.

Keywords: Endovascular aneurysm repair; hostile artery anatomy; iliac artery; octogenarian.

## ÖZ

Amaç: Bu çalışmada, hasta arter anatomisi (HAA) olan oktogeneryan hastalarda endovasküler aort anevrizması tamiri (EVAR) sonrası sonuçlar değerlendirildi ve normal arter anatomisi (FAA) veya HAA olan oktogeneryan hastaların EVAR sonrası bir yıllık sonuçları karşılaştırıldı.

Hastalar ve Yöntemler: Abdominal aort anevrizması (AAA) nedeniyle Ocak 2013 - Ocak 2017 tarihleri arasında ameliyat edilen ardışık 31 oktogeneryan erkek hasta (ort. yaş 82±1.8 yıl; dağılım 81-89 yıl) geriye dönük olarak incelendi ve FAA veya HAA olmak üzere iki gruba ayrıldı. HAA; iliyak arterlerde herhangi bir noktada anevrizma (erkeklerde ≥17 mm, kadınlarda ≥15 mm), arterde ciddi darlık (≥50%) bulunması veya iliyak arterde ciddi kıvrımlar olarak tanımlandı. Hastaların demografik verileri, ameliyat detayları, 30 günlük ve bir yıllık sonuçları kaydedildi.

**Bulgular:** Otuz bir hastanın 14'ünde (%45) HAA vardı. Teknik başarı her iki grup için %100 idi. Kontrol anjiyografide iki grupta da tip 1a kaçak izlenmedi. HAA'lı hastalarda tip 1b kaçaklar için daha fazla ameliyat sırası ek işlem gerekti (p=0.019). Total kontrast madde kullanımı HAA grubunda daha yüksekti (p=0.014). Otuzuncu gündeki izlemde kreatinin düzeyi HAA grubunda daha yüksekti (p=0.009). HAA'lı dört hastada akut böbrek yetmezliği gelişti (p=0.034). Ameliyat ve hastanede kalış süreleri HAA grubunda daha yüksekti (p=0.041, p=0.019). Bir yıllık izlem sonunda, tüm nedenlere bağlı ölümde iki grup arasında anlamlı farklılık bulunmadı. HAA'lı üç hasta kronik böbrek yetmezliği nedeniyle diyalize girmeye devam etmektedir (p=0.042).

Sonuç: Abdominal aort anevrizması tamirleri HAA'lı oktogeneryan hastalarda FAA'lı hastalara kıyasla daha fazla ek işlem gereksinimi, kontrast madde kullanımı, daha yüksek kreatinin değeri, daha sık böbrek yetmezliği gelişimi ve uzamış hastanede kalış süresiyle ilişkili bulundu.

Anahtar sözcükler: Endovasküler anevrizma tamiri; hasta arter anatomisi; iliyak arter; oktogeneryan.

#### Received: December 07, 2017 Accepted: December 18, 2017

Correspondence: Dilşad Amanvermez Şenarslan, MD. Manisa Celal Bayar Üniversitesi Tıp Fakültesi, Kalp ve Damar Cerrahisi Anabilim Dalı, 45030 Yunusemre, Manisa, Turkey. e-mail: damanvermez@yahoo.com

Citation:

Kurdal AT, Amanvermez Şenarslan D, Yıldırım F, İşkesen Aİ, Cerrahoğlu M, Tetik Ö. Outcomes of endovascular aortic aneurysm repair in octogenarians with hostile iliac artery anatomy. Damar Cer Derg 2017;26(3):91-97 As life expectancies rise, octogenarians with abdominal aortic aneurysms (AAAs) will be seen more frequently in clinical practice.<sup>[1]</sup> Mortality rates for elderly patients ( $\geq$ 80 years) undergoing AAA repair remain higher than in younger patients.<sup>[2]</sup> Endovascular aortic aneurysm repair (EVAR) has been described as a safe and successful means to manage AAA in the elderly.<sup>[3,4]</sup>

Unfavorable morphology of the aneurysm, adverse anatomic characteristics of the infrarenal aortic neck, and hostile artery anatomy (HAA) have restricted the widespread applicability of EVAR.<sup>[5,6]</sup> Tortuous artery access makes the performance of conventional EVAR more difficult.<sup>[7,8]</sup>

Several groups have studied outcomes of EVAR in octogenarians. In one, authors reported that endovascular repair among elderly patients was associated with less morbidity and mortality compared with open repair.<sup>[1]</sup> Another study found that elective EVAR in patients aged  $\geq 80$  years was associated with significantly lower immediate postoperative mortality and morbidity than open repair and should be considered the treatment of choice in these frail patients.<sup>[9]</sup> Nevertheless, published data on outcomes of EVAR in octogenarians with HAA are insufficient. Therefore, in this study, we aimed to evaluate the outcomes following EVAR in octogenarian patients with HAA and compare the one-year results of octogenarian patients with favorable artery anatomy (FAA) or HAA after EVAR.

## PATIENTS AND METHODS

A total of 31 octogenarian male patients (mean age 82±1.8 years; range 81 to 89) treated with elective EVAR between January 2013 and January 2017 were retrospectively analyzed from a prospective database maintained by the division of cardiovascular surgery at Medicine Faculty of Manisa Celal Bayar University. Endovascular treatment protocol of patients was adopted from a previous report.<sup>[10]</sup> Preoperatively, all patients underwent computed tomography (CT) imaging. Aneurysm stent planning maps were produced prior to EVAR using a Vital 3D Recon device (Toshiba Medical Systems, the Netherlands). For data analysis, patients were divided into two groups based on arterial access anatomy. Hostile artery anatomy was defined as presence of iliac artery aneurysm (≥17 mm in males or ≥15 mm in females) at any point, severe (≥50%) artery stenosis, or severe tortuosity of iliac artery ('S' appearance) (Figures 1 and 2).[11] If present, patients with hostile neck anatomy were excluded. Our clinical protocol is to preferentially perform EVAR in AAA patients over the age of 65 years. The Endurant II EVAR device (Medtronic Cardiovascular, Santa Rosa, CA, USA) was used in

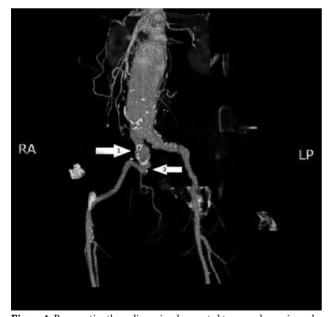

Figure 1. Preoperative three-dimensional computed tomography angiography reconstruction. Arrow 1: A right common iliac aneurysm; Arrow 2: A severely tortuous right iliac artery with "S" appearance.

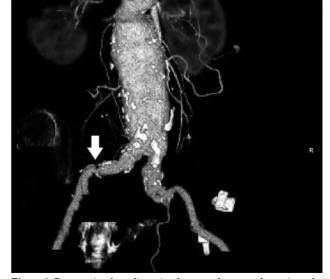

**Figure 2.** Preoperative three-dimensional computed tomography angiography (reversed reconstruction). Arrow: Severe stenosis in left external iliac artery.

Table 1. Patient demographics and risk factors according to arterial access anatom	y

Variables		]							
	n	%	Mean±SD	Min-Max	n	%	Mean±SD	Min-Max	р
Age (year)			82±1.8				82±1.6		0.312
Gender									
Male	14				17				1.000
Previous angiography for any reason									
(in 6 months)	0/14	0			0/17	0			-
Heart rate (beats/min)			74±10				76±9		0.442
Hemoglobin (mmol/L)			$10.3 \pm 1.4$				$10.6 \pm 2.1$		0.213
Creatinine (mg/dL)			$1.1 \pm 0.2$	0.9-1.3			$1.2 \pm 0.2$	1.0-1.4	0.308
Diabetes mellitus	1/14	7			1/17	6			0.547
Smoking	6/14	4			7/17	42			0.416
Hypertension	8/14	57			9/17	53			0.510
Hyperchlosteremia	3/14	21			5/17	29			-288‡
Ischemic heart disease	5/14	36			5/17	29			0.305
Peripheral artery disease	5/14	36			6/17	35			0.301
Cerebrovascular disease	3/14	21			5/17	29			0.288
Pulmonary disease	7/14	50			7/17	42			0.668
Chronic renal failure	0/14	0			0/17	0			-
Statin therapy	3/14	21			5/17	29			0.348
Antiplatelet therapy	8/14	57			9/17	53			0.621

all patients. Iodixanol (Opakim AS, Istanbul, Turkey) was used as the contrast agent in all patients. The study protocol was approved by the Medicine Faculty of Manisa Celal Bayar University Ethics Committee. A written informed consent was obtained from each patient. The study was conducted in accordance with the principles of the Declaration of Helsinki.

Technical success was defined as successful delivery and deployment of the endograft, without unintentional coverage of renal or visceral arteries, followed by successful removal of the delivery system and the absence of either a type 1 or 3 endoleak at the end of the operation. Completion angiography was performed to document any possible endoleak and other endograft-related complications. The duration of the operation was defined as the time between arterial cutdown and closure.

Baseline characteristics such as age, gender, heart rate, hemoglobin level, creatinine level, statin therapy, antiplatelet therapy, and lifestyle variables including smoking were recorded. Comorbidities such as ischemic heart disease, peripheral artery disease, chronic renal failure, hypertension, cerebrovascular disease (previous transient ischemic attack or stroke), hypercholesterolemia, chronic obstructive pulmonary disease, and diabetes mellitus (controlled by diet, tablet or insulin dependent types) were also recorded. Specific variables related to AAA were AAA diameter,

Variable	Hostile	Hostile artery anatomy (n=14)				Favorable artery anatomy (n=17)				
	n	%	Mean±SD	n	%	Mean±SD	р			
Suprarenal angulation (°)			32±16			34±17	0.217†			
Infrarenal angulation (°)			23±17			27±13	0.119†			
Neck length (mm)			31±11			32±14	$0.177^{+}$			
Neck diameter (mm)			23±4			21±4	$0.213^{+}$			
Right iliac diameter (mm)			11±2			14±2	$0.043^{+}$			
Left iliac diameter (mm)			11±2			14±3	$0.022^{+}$			
Right femoral diameter (mm)			8±2			10±1	0.090†			
Left femoral diameter (mm)			8±1			10±1	$0.130^{+}$			
Excessive (>50%) vessel stenosis	5/14	36		0/17	0		0.041‡			
Iliac aneurysm	2/14	14		0/17	0		0.172‡			
S-shaped iliac artery	7/14	50		0/17	0		0.007‡			

Table 9. Baseling an automatic access shows staristics according to automial access and any

SD: Standard deviation; † Fischer's exact test; ‡ T-test.

Variables		Hostile artery anatomy				Favorable artery anatomy				
	n	%	Mean	Min-Max	n	%	Mean	Min-Max	р	
Duration of procedure (min)			154	92-189			107	79-124	0.041†	
General anesthesia	6/14	43			7/17	41			0.817	
Regional anesthesia	8/14	57			10/17	59			0.614	
Iodixanol (ml)			134	81-165			96	69-119	0.014†	
Bifurcated endograft	9/14	64			16/17	94			0.021	
Uniiliac endograft	5/14	36			1/17	6			0.043	
Endoleaks										
Endoleak type 1a	0/14	29			0/17	26			-	
Endoleak type 1b	6/14	43			0/17	0			0.019	
Endoleak type 2	1/14	7			1/17	6			0.792	
Endoleak type 3	0/14	0			0/17	0			-	
Endoleak type 4	0/14	0			0/17	0			-	
Balloon angioplasty	4/14	29			0/17	0			0.021	
Intraoperative interventions										
Balloon dilatation	5/14	36			0/17	0			0.012	
Graft extension	3/14	21			0/17	0			0.042	

symptoms and morphology. Medication history was including statin or antiplatelet therapy.

Patients who underwent EVAR were followedup postoperatively at one and 12 months. At each follow-up appointment, CT scanning was performed, and adverse events and standard EVAR follow-up data (technical failure, endoleaks, migration, sac expansion, rupture, reinterventions, kidney failure, 30-day mortality) were recorded.<sup>[12,13]</sup> Our follow-up protocol was designed according to EVAR trial.

## Statistical analysis

Follow-up data were analyzed using IBM SPSS software for Windows version 20.0 (IBM Corp.,

Armonk, NY, USA). Values were reported as mean ± standard deviation. Categorical variables were presented as frequencies with percentages. Fisher's exact test was used for categorical variables. Mean differences were assessed using independent t-test and p value <0.05 was considered statistically significant. The Kaplan-Meier method was used to estimate survival distributions (all-cause mortality) for both groups.

## RESULTS

Of the patients, 14 had HAA while 17 had FAA. Demographic data, hemodynamic status, serum creatinine, hemoglobin, and baseline risk factors of

Table 4. Patient outcomes at	oostoperative 30-days, according	to arterial access anatomy
rubic is r uticiti outcomes ut	ostoperative of aujo, according	to al ter far access anatomy

Variables		H							
	n	%	Mean±SD	Min-Max	n	%	Mean±SD	Min-Max	р
Endoleak type 1a	0/14	0			0/17	0			-
Endoleak type 1b	0/14	0			0/17	0			-
Endoleak type 2	2/14	14			1/17	6			$0.86^{*}$
Endoleak type 3	0/14	0			0/17	0			
Endoleak type 4	0/14	0			0/17	0			-
Endograft occlusion	1/14	7			0/17	0			$0.213^{*}$
Endograft migration	0/14	0			0/17	0			$0.308^{*}$
Clinical outcomes									
Surgical procedure <sup>†</sup>	1/14	7			0/17	0	$0.225^{*}$		
Endovascular procedure	0/14	0			0/17	0	-		
Aneurysm rupture	0/14	0			0/17	0	-		
All cause mortality	0/14	0			0/17	0	-		
Creatinine (mg/dL)			$2.4 \pm 0.4$	1.8-4.3			1.4±0.3	1.1-1.7	0.009¶
Acute kidney failure‡	4/14	29			0/17	0			$0.034^{*}$
Duration of hospitalization (day)			5±1.3				3±0.4		$0.019\P$

.....

the study groups were presented in Table 1. There was no significant difference between two groups in terms of age, gender, hemodynamic stability, or risk factors. Baseline aneurysm and artery access characteristics were listed in Table 2. Of the 14 patients, HAA was defined due to S-shaped iliac artery in seven, an excessively stenosed vessel in five, and iliac aneurysm in two.

Intraoperative results were displayed in Table 3. Operation time was significantly longer in patients with HAA (154 [92-189] min vs. FAA 107 [79-124] min p=0.041). Total amount of used contrast agent was significantly higher for HAA patients (HAA 134 [81-165] mL vs. FAA 96 (69-119) mL, p=0.014). Balloon angioplasty without stenting was used to address iliac artery stenosis for four patients with HAA (p=0.021). The necessity for an aorta uniiliac device was significantly higher in HAA patients (36% of HAA patients vs. 6% of FAA patients, p=0.043).

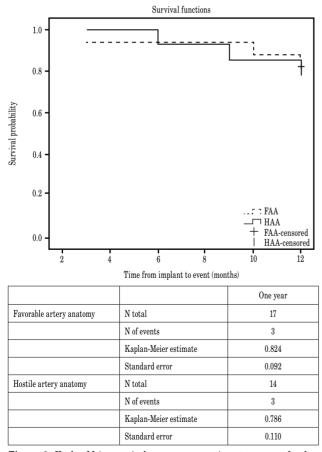

Figure 3. Kaplan-Meier survival curves representing at one year freedom from all cause mortality (log-rank, p=0.786). FAA: Favorable artery anatomy; HAA: Hostile artery anatomy.

Intraoperative type 1b endoleaks were more frequent in the HAA group (p=0.019). Type 2 endoleak was seen in two patients; one patient with HAA and one with FAA (p=0.792). All endoleaks were successfully managed during the initial procedure. Technical success was 100% for both groups.

Thirty-day outcome results were given in Table 4. No patient in either group died within 30-days of operation. Imaging at one month was performed in all 31 patients. An endograft limb occlusion was observed in one patient with HAA, which was corrected by a femoro-femoral bypass. Creatinine levels were significantly higher in the HAA group at one month (p=0.009). Four HAA (29%) and no FAA patients developed acute kidney failure (p=0.034). Hospital stay was significantly longer in the HAA group (HAA 5±1 [3-14] days vs. FAA 3±0 [3-5] days p=0.019).

Imaging at one year was performed for 25 patients (81%). No endoleak was detected in any patient. Freedom from all-cause mortality was similar in both groups (FAA 82% vs. HAA 78%, p=0.786, Figure 3). Three HAA (21%) versus no FAA patients were on dialysis for chronic renal failure (p=0.042). At one-year follow-up, three patients with HAA had died (one each from chronic obstructive pulmonary disease, cardiac failure, and sepsis of unknown origin). In the FAA group, three patients had also died (one each from chronic obstructive pulmonary disease, cardiac failure, and sepsis of unknown origin). In the FAA group, three patients had also died (one each from chronic obstructive pulmonary disease, cardiac failure, and cancer).

## DISCUSSION

Almost half of our octogenarians undergoing EVAR had HAA in their aortas; this was mostly due to iliac artery tortuosity and stenosis. Difficult iliac and aortic access remains a challenge in the endovascular management of abdominal and thoracic aortic aneurysms. Unfortunately, patients with severe comorbidities often have anatomically complex lesions that are not amenable to EVAR, which suggests that there is an association between other clinical problems and the anatomical complexity of the infrarenal aorta.<sup>[14]</sup> Despite advances in endograft design and lower-profile systems, many patients still have common and external iliac artery occlusive disease and tortuosity that preclude successful endovascular repair.<sup>[14]</sup>

In their study of preoperative angiography and open treatment of AAA, Brewster et al.<sup>[15]</sup> described that concomitant AAA and iliac occlusive disease occur in up to 40% of the patients. As age increases, iliac tortuosity and arterial calcifications also increase significantly. This situation increases the difficulty of EVAR in the elderly, the population that is most likely to experience the greatest benefit with EVAR.<sup>[14]</sup> Because of the retrospective design of this study, preprocedural planning was not taken into consideration. However, advancements in device and delivery system profiles, intraprocedural adjuncts and experience gained with EVAR continue to expand its clinical indications.

Slater et al.<sup>[16]</sup> found that increased tortuosity was associated with a more complex endovascular repair, as reflected by longer fluoroscopy time, use of more contrast agent, use of extender modules, and more frequent use of arterial reconstruction. Our results were similar to theirs, in that the mean duration of the operation, amount of contrast agent used, and use of balloon dilatation and graft extension were significantly greater in our HAA patients.

Our study has shown that patients with HAA can be treated adequately with EVAR with higher rates of early type 1b intraoperative endoleak (43% for HAA and 0% for FAA, p=0.019) and occasional other intraoperative interventions. Patients with endoleak should undergo reinterventions to correct the endoleak, which may be reflected in the increased aneurysm-related morbidity as reported before by Parıldar and Posacıoglu<sup>[17]</sup> in this group of patients.

In the present study, many patients had several comorbidities that precluded open repair. However, given the high number of secondary interventions in HAA patients, some clinicians may feel that it is more rational for these patients to undergo open repair if they are good-risk patients. Therefore, prospective randomized studies should be performed to compare EVAR with open repair before the routine use of EVAR in such elderly HAA patients.

Acute kidney injury after any type of intervention is associated with a mortality rate as high as 80%, as well as increased morbidity and longer hospitalizations.<sup>[18,19]</sup> Acute kidney injury after EVAR has been documented in several studies, with incidences ranging from 1% to 19% for elective repair and up to 23% in those with a ruptured AAA.<sup>[20-22]</sup> Beyond other factors, such as suprarenal fixation, accessory renal artery coverage, systemic inflammatory response, renal microembolization and blood loss, EVAR necessitates the administration of a considerable amount of contrast. Therefore, these patients have increased risk for developing acute kidney injury. During the repair of complex aneurysms, deployment of the EVAR device requires more operating time and results in greater blood loss and use of more contrast agent.<sup>[23,24]</sup> Indeed, in our study, about one-fourth (n=4) of our HAA patients developed acute renal failure, which required dialysis therapy. Three of them were still on dialysis therapy after one year. Compared to FAA patients, strategies to prevent acute kidney injury in HAA patients must be taken into consideration more seriously before proceeding with EVAR.

Current information for shared decision making is inadequate regarding proceeding with EVAR in patients with HAA. To date, no randomized prospective trial has investigated the association between specific HAA parameters and outcomes of EVAR vs. open AAA repair. In octogenarians with FAA, it is reasonable to perform EVAR, because better results can be achieved with fewer complications. In the study of ruptured AAA patients by van Beek et al.,<sup>[25]</sup> mortality after open repair was found comparable in those with friendly and hostile aortoiliac anatomy. In the study of Sailer et al.<sup>[24]</sup> on AAA patients, those with HAA needed an increased number of adjunctive procedures, which reflected the anatomic complexity and the requirement for advanced technical expertise and experience of the interventionalist. Although the mortality rate in our two patient groups was similar, patients with HAA had higher peri- and postoperative morbidity than FAA patients.

Our study has some limitations due to its retrospective design, small number of patients, and relatively short follow-up period. We should continue the surveillance of these patients to evaluate the long-term impact of performing EVAR for HAA. In addition, we excluded patients with hostile neck anatomy, which may have resulted in errors due to selection bias.

In conclusion, EVAR is increasingly being used in the HAA setting and is technically feasible and safe. Despite good technical success, AAA repair in octogenarians with HAA is associated with more adjunctive procedures, higher usage of contrast agent, higher creatinine levels, higher incidence of kidney failure, and longer hospitalizations compared to FAA patients. From the present analysis, it may be concluded that EVAR should be used more cautiously in elderly patients with HAA due to these complications. The decision to undergo AAA repair should be made carefully, fully discussing the pros and cons of EVAR in elderly patients and their family.

#### Declaration of conflicting interests

The authors declared no conflicts of interest with respect to the authorship and/or publication of this article.

#### Funding

The authors received no financial support for the research and/or authorship of this article.

## REFERENCES

- 1. Raval MV, Eskandari MK. Outcomes of elective abdominal aortic aneurysm repair among the elderly: endovascular versus open repair. Surgery 2012;151:245-60.
- Giles KA, Schermerhorn ML, O'Malley AJ, Cotterill P, Jhaveri A, Pomposelli FB, et al. Risk prediction for perioperative mortality of endovascular vs open repair of abdominal aortic aneurysms using the Medicare population. J Vasc Surg 2009;50:256-62.
- 3. Minor ME, Ellozy S, Carroccio A, Oak J, Chae K, Agarwal G, et al. Endovascular aortic aneurysm repair in the octogenarian: is it worthwhile? Arch Surg 2004;139:308-14.
- Henebiens M, Vahl A, Koelemay MJ. Elective surgery of abdominal aortic aneurysms in octogenarians: a systematic review. J Vasc Surg 2008;47:676-81.
- de Vries JP. The proximal neck: the remaining barrier to a complete EVAR world. Semin Vasc Surg 2012;25:182-6.
- Bischoff MS, Peters AS, Meisenbacher K, Böckler D. Challenging access in endovascular repair of infrarenal aortic aneurysms. J Cardiovasc Surg (Torino) 2014;55:75-83.
- 7. Wu N, Liu C, Fu Q, Zeng R, Chen Y, Yang G, et al. Endovascular aneurysm repair in emergent ruptured abdominal aortic aneurysm with a 'real' hostile neck and severely tortuous iliac artery of an elderly patient. BMC Surg 2014;14:11.
- Zeng Q, Huang L, Huang X, Peng M. Endovascular repair of abdominal aortic aneurysm with severely angulated neck and tortuous artery access: case report and literature review. BMC Surg 2015;15:20.
- Biancari F, Catania A, D'Andrea V. Elective endovascular vs. open repair for abdominal aortic aneurysm in patients aged 80 years and older: systematic review and metaanalysis. Eur J Vasc Endovasc Surg 2011;425:571-6.
- Stather PW, Sayers RD, Cheah A, Wild JB, Bown MJ, Choke E. Outcomes of endovascular aneurysm repair in patients with hostile neck anatomy. Eur J Vasc Endovasc Surg 2012;44:556-61.
- Johnston KW, Rutherford RB, Tilson MD, Shah DM, Hollier L, Stanley JC. Suggested standards for reporting on arterial aneurysms. Subcommittee on Reporting Standards for Arterial Aneurysms, Ad Hoc Committee on Reporting

Standards, Society for Vascular Surgery and North American Chapter, International Society for Cardiovascular Surgery. J Vasc Surg 1991;13:452-8.

- 12. Chaikof EL, Blankensteijn JD, Harris PL, White GH, Zarins CK, Bernhard VM, et al. Reporting standards for endovascular aortic aneurysm repair. J Vasc Surg 2002;35:1048-60.
- Boyle JR, Thompson MM, Vallabhaneni SR, Bell RE, Brennan JA, Browne TF, et al. Pragmatic minimum reporting standards for endovascular abdominal aortic aneurysm repair. J Endovasc Ther 2011;18:263-71.
- 14. Early H, Atkins M. Technical tips for managing difficult iliac access. Semin Vasc Surg 2012;25:138-43.
- Brewster DC, Retana A, Waltman AC, Darling RC. Angiography in the management of aneurysms of the abdominal aorta. Its value and safety. N Engl J Med 1975;292:822-5.
- 16. Slater BJ, Harris EJ, Lee JT. Anatomic suitability of ruptured abdominal aortic aneurysms for endovascular repair. Ann Vasc Surg 2008;22:716-22.
- Parıldar M, Posacıoglu H. Endoleaks after endovascular aortic aneurysm repair: definition and treatment. Turk Gogus Kalp Dama 2011;19:46-50.
- Morgera S, Kraft AK, Siebert G, Luft FC, Neumayer HH. Long-term outcomes in acute renal failure patients treated with continuous renal replacement therapies. Am J Kidney Dis 2002;40:275-9.
- Johnston KW. Multicenter prospective study of nonruptured abdominal aortic aneurysm. Part II. Variables predicting morbidity and mortality. J Vasc Surg 1989;9:437-47.
- 20. Wald R, Waikar SS, Liangos O, Pereira BJ, Chertow GM, Jaber BL. Acute renal failure after endovascular vs open repair of abdominal aortic aneurysm. J Vasc Surg 2006;43:460-6.
- Giles KA, Hamdan AD, Pomposelli FB, Wyers MC, Dahlberg SE, Schermerhorn ML. Population-based outcomes following endovascular and open repair of ruptured abdominal aortic aneurysms. J Endovasc Ther 2009;16:554-64.
- 22. Bulut Ö, Demirağ MK. Short and mid-term quality of life and outcomes following endovascular and open surgical repair of abdominal aortic aneurysms. Turk Gogus Kalp Dama 2013;21:639-45.
- Saratzis AN, Goodyear S, Sur H, Saedon M, Imray C, Mahmood A. Acute kidney injury after endovascular repair of abdominal aortic aneurysm. J Endovasc Ther 2013;20:315-30.
- 24. Sailer AM, Nelemans PJ, van Berlo C, Yazar O, de Haan MW, Fleischmann D, et al. Endovascular treatment of complex aortic aneurysms: prevalence of acute kidney injury and effect on long-term renal function. Eur Radiol 2016;26:1613-9.
- 25. van Beek SC, Reimerink JJ, Vahl AC, Wisselink W, Reekers JA, Legemate DA, et al. Outcomes after open repair for ruptured abdominal aortic aneurysms in patients with friendly versus hostile aortoiliac anatomy. Eur J Vasc Endovasc Surg 2014;47:380-7.