DOI: 10.9739/tjvs.2019.231 www.turkishjournalofvascularsurgery.org

Percutaneous thoracic endovascular aortic repair of an ascending aortic pseudoaneurysm: A case report

Michael Megaly^{1,2}, Gaurav Sharma³, Tariku Gudura³, Paul Jones³

¹Minneapolis Heart Institute, Minneapolis, MN, USA ²Division of Cardiology, Hennepin Healthcare, Minneapolis, MN, USA ³Department of Cardiology, Mercy Hospital and Medical Center, Chicago, IL, USA

ABSTRACT

Treatment of ascending aortic aneurysms is currently based on either surgical approach or hybrid surgery. Type A dissections can be treated by endovascular interventions. Herein, we report a case of percutaneous thoracic endovascular aortic repair of an ascending aortic pseudoaneurysm using a physician-modified 80 mm Zenith TX2 TAA endograft.

Keywords: Ascending aortic pseudoaneurysm; percutaneous thoracic endovascular aortic repair; thoracic endovascular aortic repair.

Thoracic aortic pseudoaneurysms are uncommon pathologies which require an intervention to avoid rupture. They are usually the result of significant thoracic trauma, both penetrating and blunt.^[1] An ascending aortic pseudoaneurysm has a high mortality rate ranging from 29-46% up to 80-90%, if ruptured.^[1,2]

Open surgical approach or hybrid surgery remain the mainstay of treatment for aneurysms related to the ascending aorta. Although endovascular repair of the descending thoracic aortic and abdominal aortic aneurysms has been well-established, using this approach to repair ascending aortic aneurysms remains challenging due to its complex anatomy.^[3] In the literature, a few case series were reported on the endovascular treatment of Type A dissection and pseudoaneurysm in the ascending aorta.^[4-7] Herein, we report a case of percutaneous thoracic endovascular aortic repair (TEVAR) of an ascending aortic pseudoaneurysm using a physician-modified 80 mm Zenith TX2 TAA endograft (Cook Inc., Bloomington, IN, USA).

CASE REPORT

A 40-year-old man was admitted with a past medical history of hypertension and a large aneurysm of the left anterior descending artery (LAD) treated with coronary artery bypass grafting (CABG) with a saphenous vein graft (SVG) to LAD. He was previously admitted for non-ST elevation myocardial infarction, when he underwent left and right heart catheterization and was found to have a large LAD aneurysm (7 cm aneurysm) with a mass effect on the LAD without obstructive coronary artery disease. He underwent an emergent CABG and the aneurysm separating the proximal and distal LAD was excised followed by SVG to LAD. This defect was repaired by closing the proximal LAD and putting a SVG to the distal LAD. He presented two years later with deep vein thrombosis (DVT) and thoracic computed tomography angiography showed a large pseudoaneurysm of the ascending aorta measuring 4.2×3.6 cm in size with a 9 mm neck (Figure 1). Then, he underwent placement of a retrievable inferior vena cava filter and thoracic aortography to better

Correspondence: Michael Megaly, MD. Hennepin County Medical Center, 701 Park Ave, Minneapolis, MN 55415, USA. e-mail: michaelmegaly@hotmail.com

Citation:

Megaly M, Sharma G, Gudura T, Jones P. Percutaneous thoracic endovascular aortic repair of an ascending aortic pseudoaneurysm: A case report. Turk J Vasc Surg 2019;28(2):113-116.

Received: July 22, 2018 Accepted: July 24, 2018 Published online: August 14, 2018

visualize the pseudoaneurysm. The pseudoaneurysm was considered to be a complication of the previous CABG. Eventually, an endovascular approach was decided upon the request of the patient.

A written informed consent was obtained from the patient. The procedure was performed under general anesthesia. A 5 French (F) introducer sheath (Cook Medical Inc., Bloomington, IN, USA) was placed into the right radial artery, followed by passage of a 5F graduated pigtail catheter (Mallinckrodt Medical, Inc., St. Louis, MO, USA) into the ascending aorta under fluoroscopic guidance. Thoracic arch aortography delineated a large saccular aneurysm emanating from the anterior surface of the ascending thoracic aorta 4 cm above the sinus of Valsalva (Figure 2). The right and left common femoral arteries (CFAs) were accessed utilizing a 5F micro-puncture system (Cook Medical Inc., Bloomington, IN, USA), followed by the placement of a 6F introducer sheath (Cook Medical Inc., Bloomington, IN, USA) into the right CFA. Two 10 F Prostar® closure devices (Abbott Vascular Inc., Santa Clara, CA, USA) were placed into the left CFA, followed by a 22F introducer sheath (Cook Medical Inc., Bloomington, IN, USA) after appropriate predilatation. The sutures were, then, secured to the sterile field. A temporary transvenous pacemaker was placed via the right common femoral vein for controlled right ventricular pacing.

As endografts designed for the ascending aorta pathology were not available, an off-label 30×80 mm Zenith TX2 TAA endograft (Cook Medical Inc., Bloomington, IN, USA) was modified to fit the ascending aorta. Modification was achieved by deploying the graft onto the sterile table and cutting off 4 cm of the proximal segment, followed by

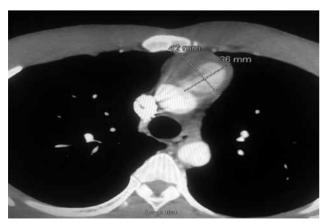

Figure 1. Thoracic computed tomography angiography scan showing ascending aortic pseudoaneurysm.

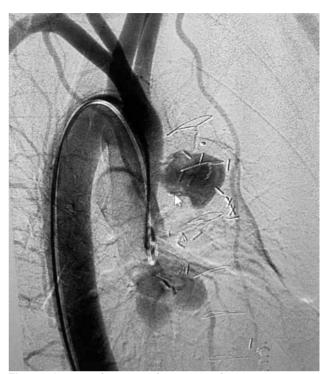

Figure 2. Aortogram showing ascending aortic pseudoaneurysm.

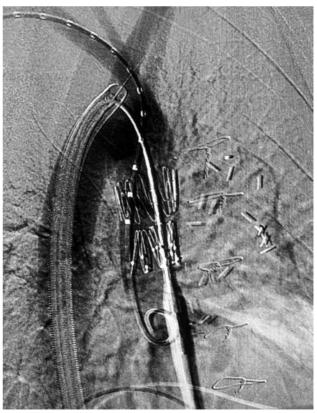

Figure 3. Post-procedural view with successful endograft deployment.

cauterizing the edges to minimize fraying. The graft was then re-inserted into the delivery system and passed over a 0.035 inch Lunderquist® wire (Cook Medical Inc., Bloomington, IN, USA) through the 22F introducer sheath and into the ascending aorta. After carefully aligning the endograft in the ascending aorta, the patient was given 18 mg intravenous adenosine, followed by the deployment of the endograft. Once the graft was deployed, right ventricular pacing was implemented, until the patient regained his intrinsic rhythm. The endograft was post-dilated with a 9F. Coda® LP balloon (Cook Medical Inc., Bloomington, IN, USA) to minimize any potential graft endoleaks. Post-intervention aortography revealed successful exclusion of the aneurysm with no endoleaks (Figure 3). This was followed by the removal of the delivery system and percutaneous closure/repair of the left common femoral arteriotomy site utilizing the pre-close technique. The patient was successfully extubated. He had an uneventful postoperative course and was discharged the following morning. The patient has been stable during clinical follow-up for two and a half years without any re-intervention or aortarelated events.

DISCUSSION

Our case report represents a purely endovascular approach in the treatment of an ascending aortic pseudoaneurysm with technical success of manually modifying an endograft designed for the descending aorta to fit the ascending aorta anatomy.

The treatment of ascending aortic pseudoaneurysms is recommended, irrespective of the size or rate of expansion, due to its higher mortality and morbidity.^[1] Open surgical repair has been the standard treatment for ascending thoracic aortic pathologies.^[8,9] However, endovascular approaches have been proven feasible in different reports, despite the challenging nature of the procedure.^[10,11]

The successful repair of different ascending aorta pathologies using the left ventricular (LV) apical approach has been reported occasionally. This was reported previously for the repair of a ruptured aortic arch using LV apical approach,^[12] and repair of an ascending thoracic pseudoaneurysm.^[5] Mussa et al.^[13] reported the endovascular repair of an ascending aortic pseudoaneurysm in a poor surgical candidate using external iliac artery access via a retroperitoneal incision. Mewhort et al.^[4] used a custom device to repair an ascending aortic pseudoaneurysm with access obtained through surgical exposure and cut down of the femoral artery. Roselli et al.^[7] reported the endovascular repair of 39 different ascending aortic pathologies with reasonable results in 2018. Older age and the closer the pathology to the annulus were independent predictors of mortality.^[7] Endovascular repair of Type A dissections has also been reported with good success rates.^[14]

In our report, we used a pure percutaneous approach which is usually preferred thanks to its shorter operation time, shorter length of stay, and less wound complications. There were no immediate complications associated with the procedure such as stroke, spinal cord ischemia, or paraplegia. In addition, no long-term complications were observed clinically during two and a half years, and no re-interventions were required.

In conclusion, endovascular approach in the treatment of ascending aortic pseudoaneurysm is feasible. However, further randomized trials and technical advancements in the grafts design are required to evaluate the clinical utility of ascending endovascular grafts and consolidate the evidence of the growing new techniques.

Declaration of conflicting interests

The authors declared no conflicts of interest with respect to the authorship and/or publication of this article.

Funding

The authors received no financial support for the research and/or authorship of this article.

REFERENCES

- 1. Kato N, Dake MD, Miller DC, Semba CP, Mitchell RS, Razavi MK, et al. Traumatic thoracic aortic aneurysm: treatment with endovascular stent-grafts. Radiology 1997;205:657-62.
- 2. Attia R, Venugopal P, Whitaker D, Young C. Management of a pulsatile mass coming through the sternum. Pseudoaneurysm of ascending aorta 35 years after repair of tetralogy of Fallot. Interact Cardiovasc Thorac Surg 2010;10:820-2.
- 3. Atar E, Belenky A, Hadad M, Ranany E, Baytner S, Bachar GN. MR angiography for abdominal and thoracic aortic aneurysms: assessment before endovascular repair in patients with impaired renal function. AJR Am J Roentgenol 2006;186:386-93.
- 4. Mewhort HE, Appoo JJ, Sumner GL, Herget E, Wong J. Alternative surgical approach to repair of the ascending aorta. Ann Thorac Surg 2011;92:1108-10.
- 5. Szeto WY, Moser WG, Desai ND, Milewski RK, Cheung AT, Pochettino A, et al. Transapical deployment of

endovascular thoracic aortic stent graft for an ascending aortic pseudoaneurysm. Ann Thorac Surg 2010;89:616-8.

- Engelbert TL, Gupta PK, Matsumura J. Percutaneous thoracic endovascular aortic repair for ascending aortic pseudoaneurysm after prosthetic aortic valve repair. J Vasc Surg Cases 2015;1:283-6.
- Roselli EE, Idrees JJ, Johnston DR, Eagleton MJ, Desai MY, Svensson LG. Zone zero thoracic endovascular aortic repair: A proposed modification to the classification of landing zones. J Thorac Cardiovasc Surg 2018;155:1381-9.
- Moon MC, Morales JP, Greenberg RK. The aortic arch and ascending aorta: are they within the endovascular realm? Semin Vasc Surg 2007;20:97-107.
- Kazui T, Washiyama N, Muhammad BA, Terada H, Yamashita K, Takinami M. Improved results of atherosclerotic arch aneurysm operations with a refined technique. J Thorac Cardiovasc Surg 2001;121:491-9.
- 10. Kato N, Shimono T, Hirano T, Ishida M, Yada I,

Takeda K. Transluminal placement of endovascular stentgrafts for the treatment of type A aortic dissection with an entry tear in the descending thoracic aorta. J Vasc Surg 2001;34:1023-8.

- Kolvenbach RR, Karmeli R, Pinter LS, Zhu Y, Lin F, Wassiljew S, et al. Endovascular management of ascending aortic pathology. J Vasc Surg 2011;53:1431-7.
- MacDonald S, Cheung A, Sidhu R, Rheaume P, Grenon SM, Clement J. Endovascular aortic aneurysm repair via the left ventricular apex of a beating heart. J Vasc Surg 2009;49:759-62.
- Mussa FF, LeMaire SA, Bozinovski J, Coselli JS. An entirely endovascular approach to the repair of an ascending aortic pseudoaneurysm. J Thorac Cardiovasc Surg 2007;133:562-3.
- 14. Masuda T, Hata M, Yamaya K, Suzuki T, Terao N. Two Cases of Endovascular Repair with the Stent Graft for Retrograde Type A Acute Aortic Dissection with Complications. Ann Thorac Cardiovasc Surg 2018 Mar 3.